

# Surgery Collaborative and Long-term Practical Experience Learning

## SCaLPEL

## Case report

Klaudija Hriberski, MD



**Co-funded by  
the European Union**

# Outpatient clinic for vascular surgery

- female 61y
- 3 day history of malaise, difficulty walking
- feet cold and pale, loss of palpable peripheral pulsation on the right, left filiform pulse above AF



# Patient history

- MPN/ET JAK-2 poz., struma nodosa, dyslipidaemia
- St post thrombectomiam AFS, AFP et AIC sec. Fogarty (03.02.2020.)
- St post PMTh AFS et AP dex,  
vvPTA AFS et AP dex; PTA AIC bill.
- Iodine allergy
- On Xarelto 15mg

Kissing stent



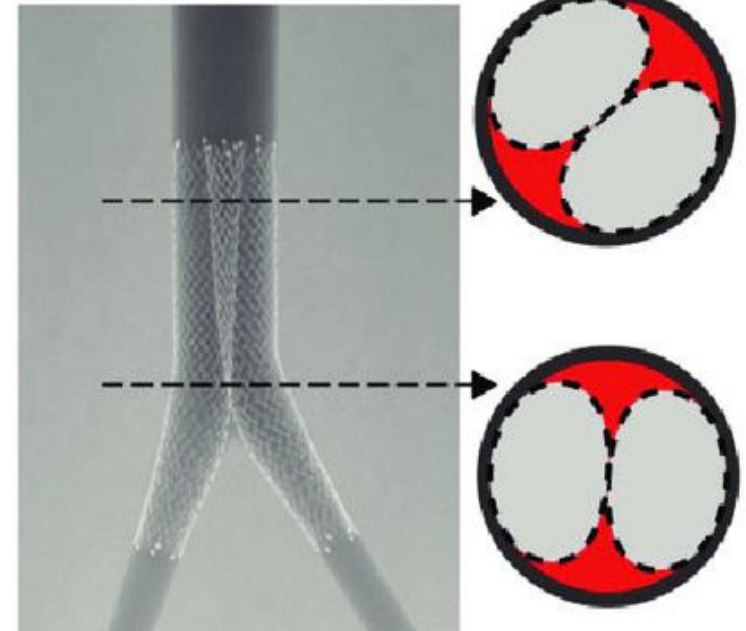

# Patient history

- 4/2022. SyLeriche–bypassaortobifemoralis
- 7/2022. Infectiobypassaortobifemoralissusp. - diverticul duodeni

# In theER

■ **Erc5.28 [1e12]/L**, Hb138 g/L, Htc0.435 L/L, **MCV 82.4 fL**, **MCH 26.1 pg**, MCHC 317 g/L, **RDW 16.4 %**, R-Ebl# 0.0 [1e9]/L, R-Ebl% <0.4 /100 Lkc, **Lkc20.1 [1e9]/L**, Eo% 0.6 %, Ba% 1.0 %, **Ne% 82.1 %**, **Ly% 11.3 %**, Mo% 5.0 %, Eo# 0.12 [1e9]/L, **Ba# 0.20[1e9]/L**, **ANC 16.46 [1e9]/L**, Ly# 2.27 [1e9]/L, **Mo# 1.00 [1e9]/L**, **Trc861 [1e9]/L**, MPV 10.0 fL, PV 1.07 , PV-INR 0.97 , APTV 28.8 s, **GLC 6.6 mmol/L**, UREJA 6.4 mmol/L, KREA 62 µmol/L, **ALP 264 U/L**, **ALT 51 U/L**, **GGT 165 U/L**, K 4.6 mmol/L, Na 139 mmol/L, **CRP 45.4 mg/L**, GF-CKD 94 mL/min/1,73m<sup>2</sup>

■ RTG normal

# CTA

Kostadinov, Biljana  
75064

z  
C: 80.0, W: 70

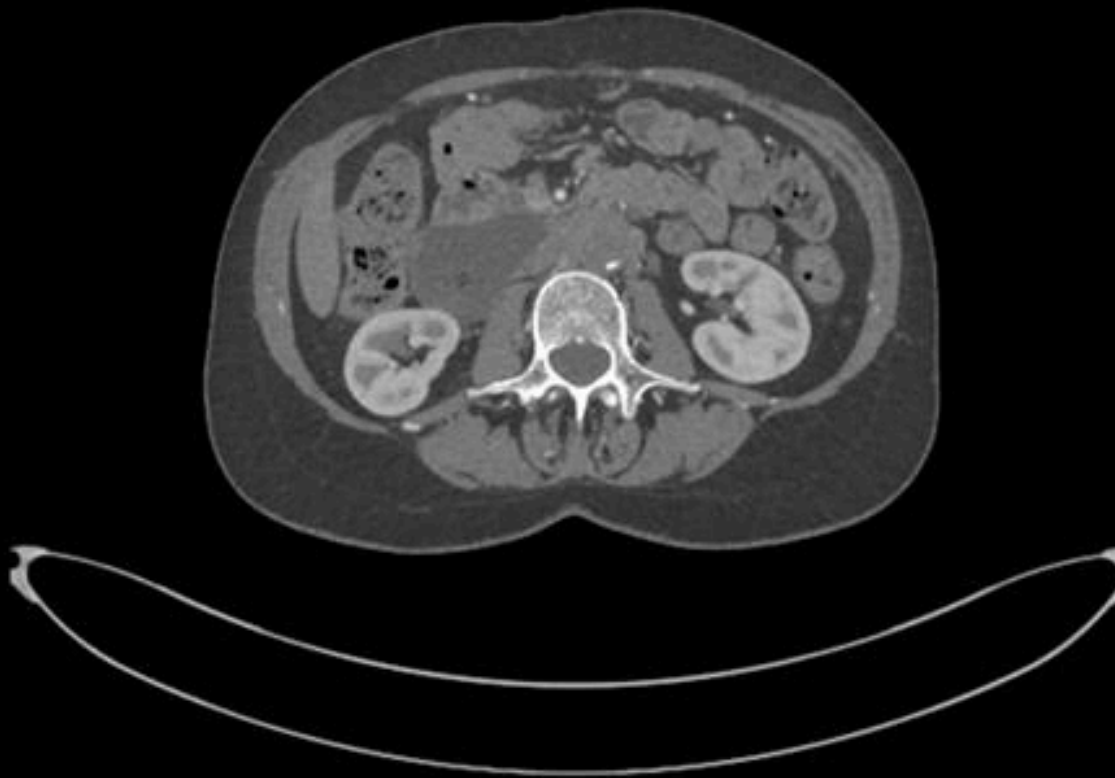

Image no: 221  
Image 221 of 1803  
3/25/2024, 1:45:44 PM

# Treatment

- ☐ Hospitalization
- ☐ Heparinization
- ☐ Surgical procedure

???

# Surgery

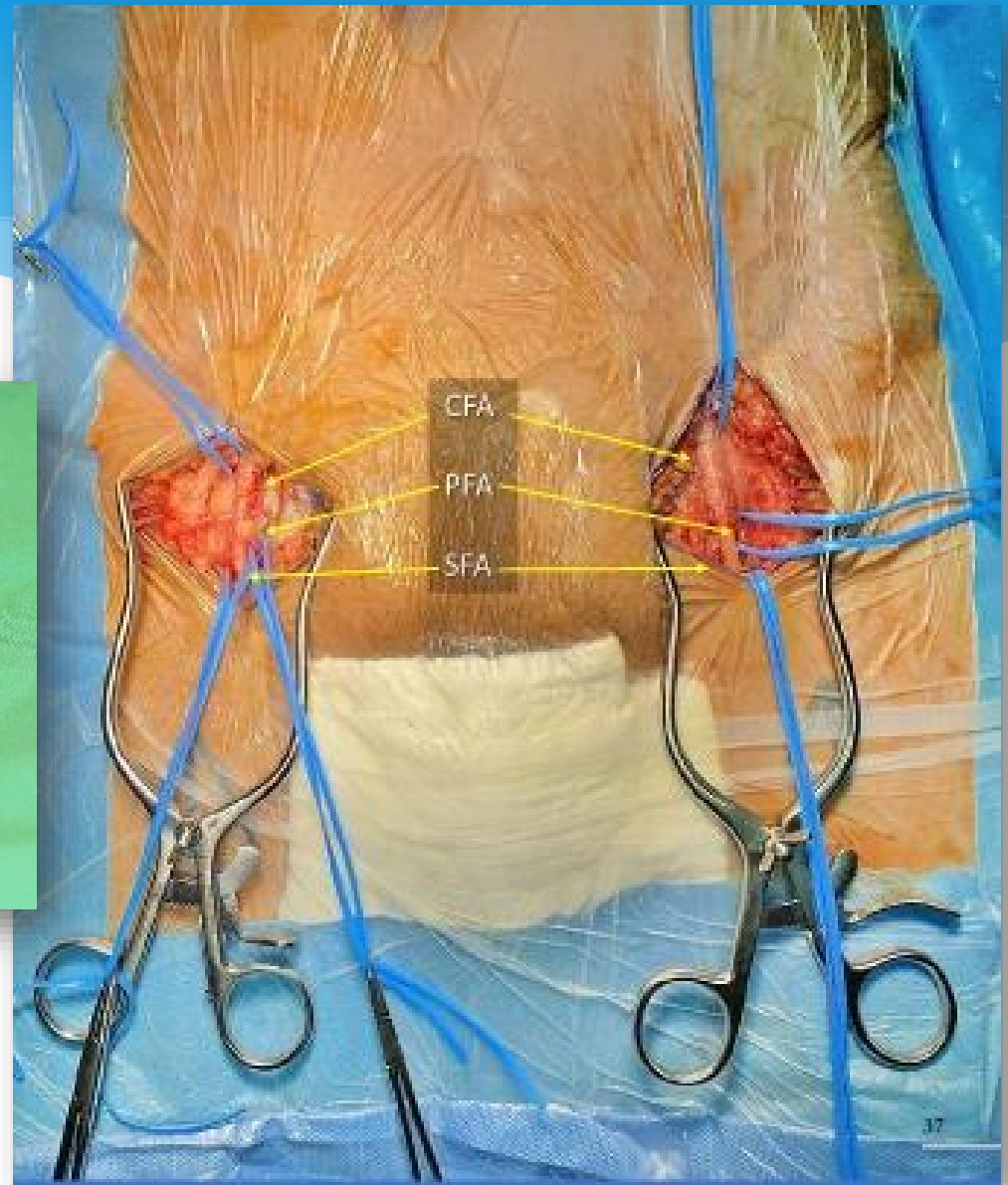

# Surgery



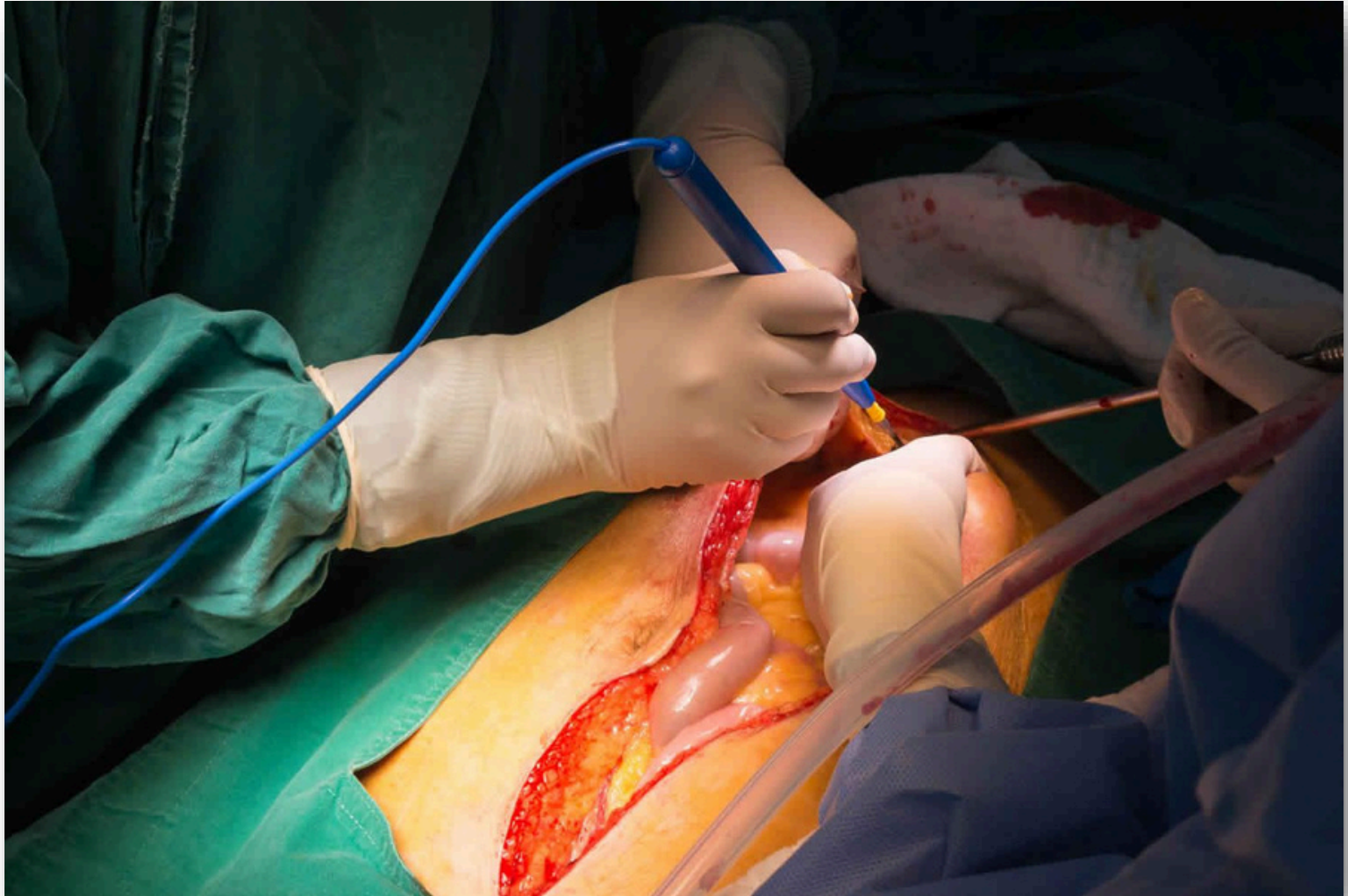

# Surgery



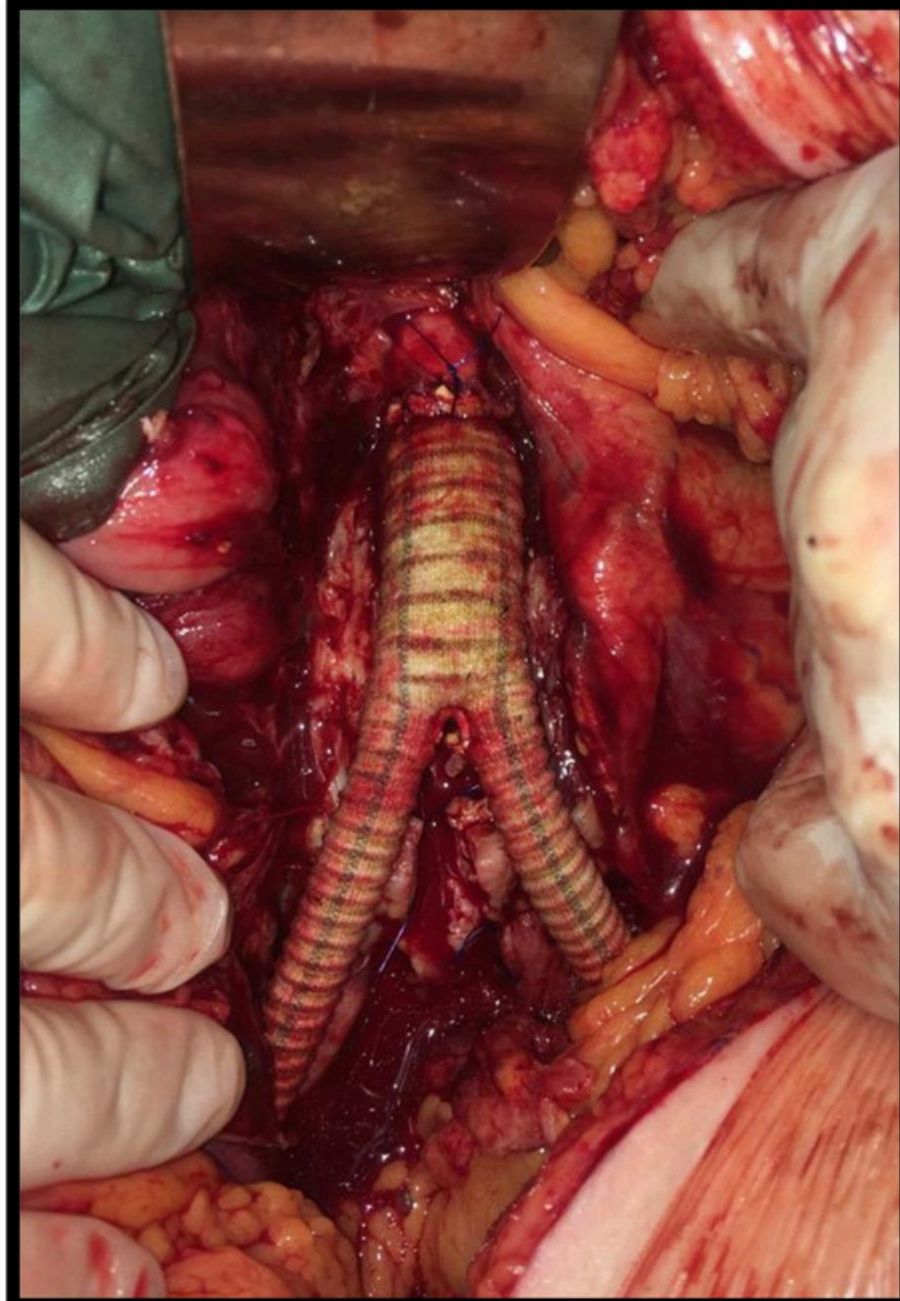

# Surgery



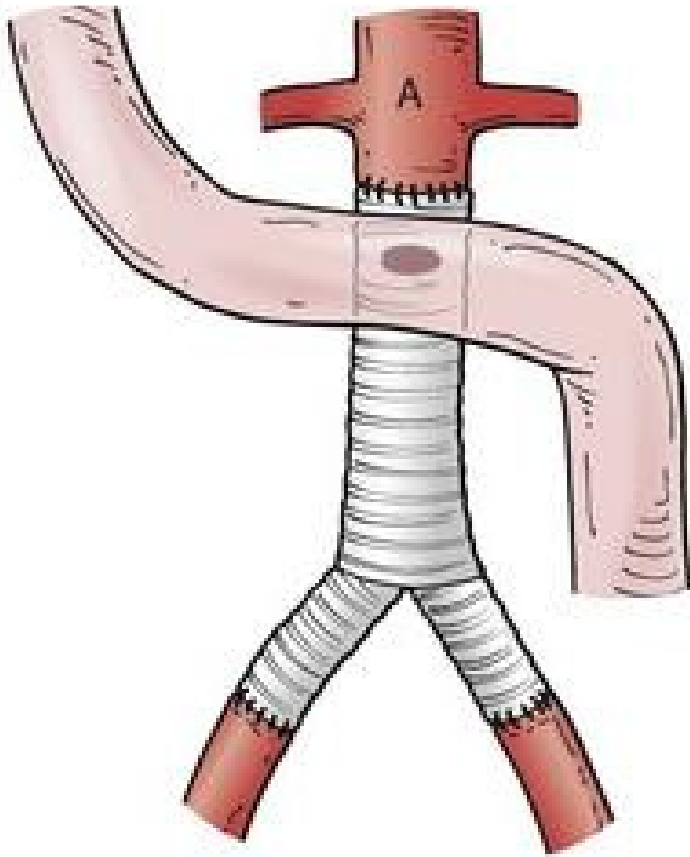

Graft enteric erosion

- abdominalsurgeons  
invitedto theOR

# Surgery



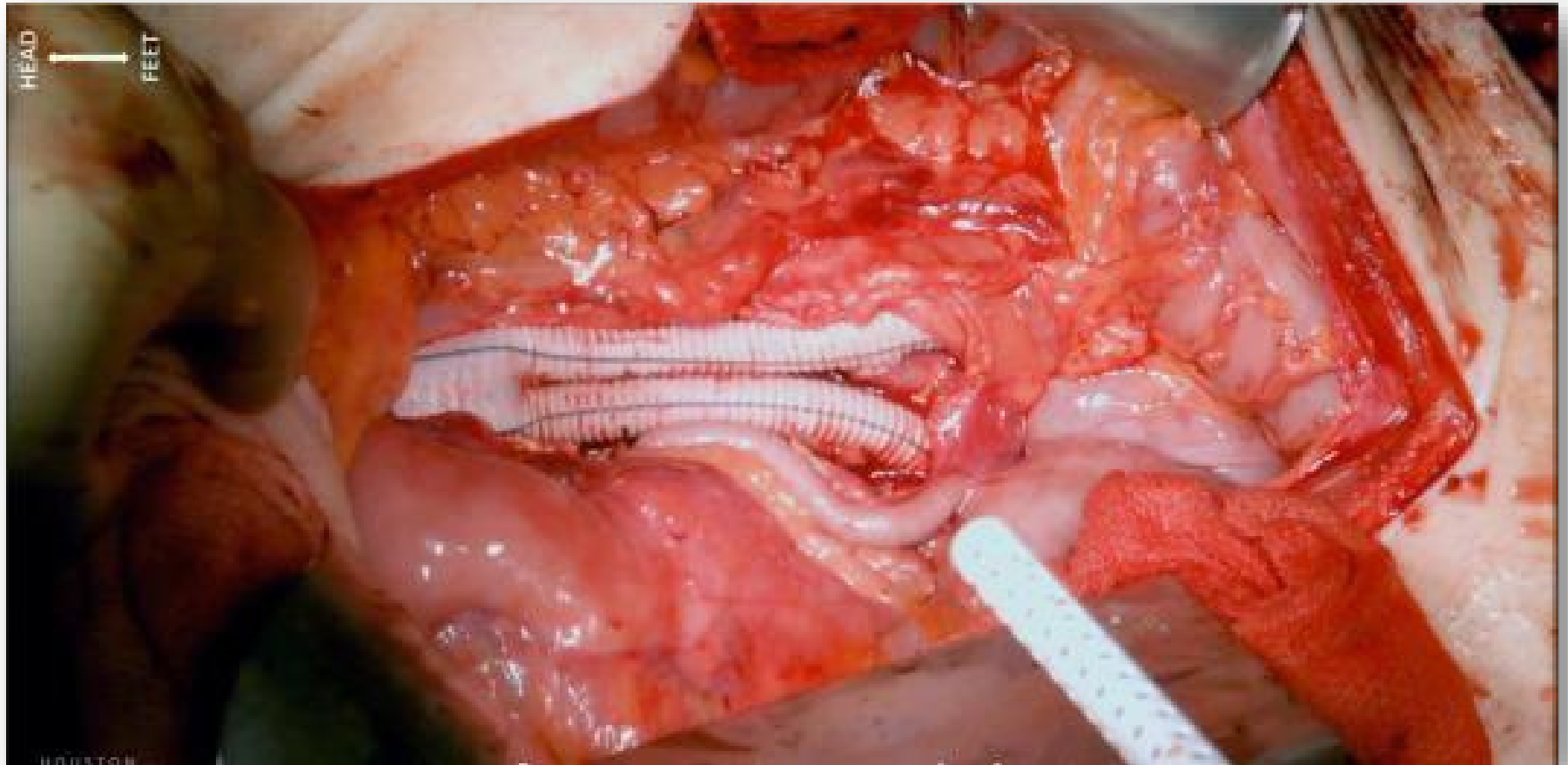

# Surgery





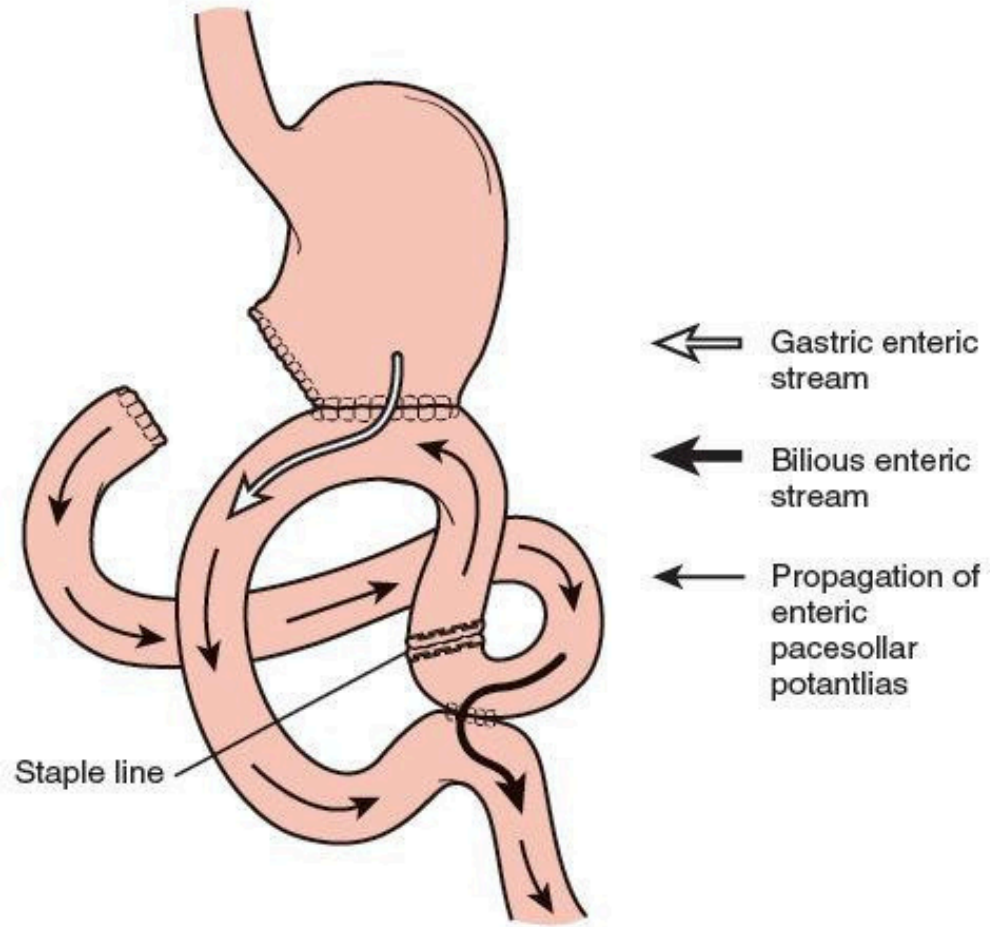

# Complication

□ Threeday post op. -bile content in abdominal drain

□ Revision procedure! –excision of duodenal partialis, excision of diverticulum, cholecystectomy, choledochotomy and T drainage



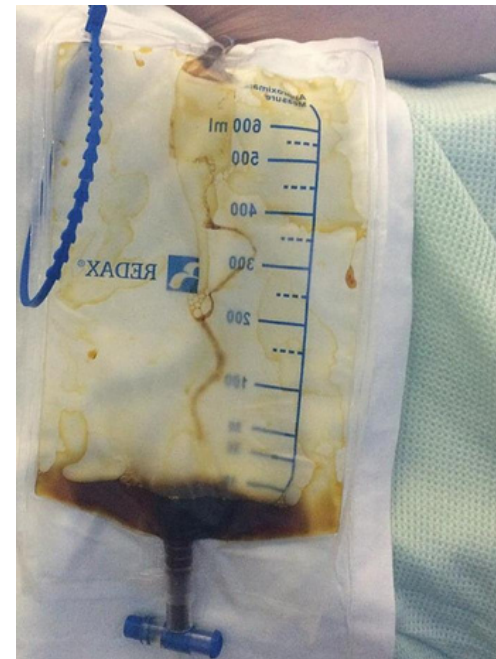

# Secondary biliography



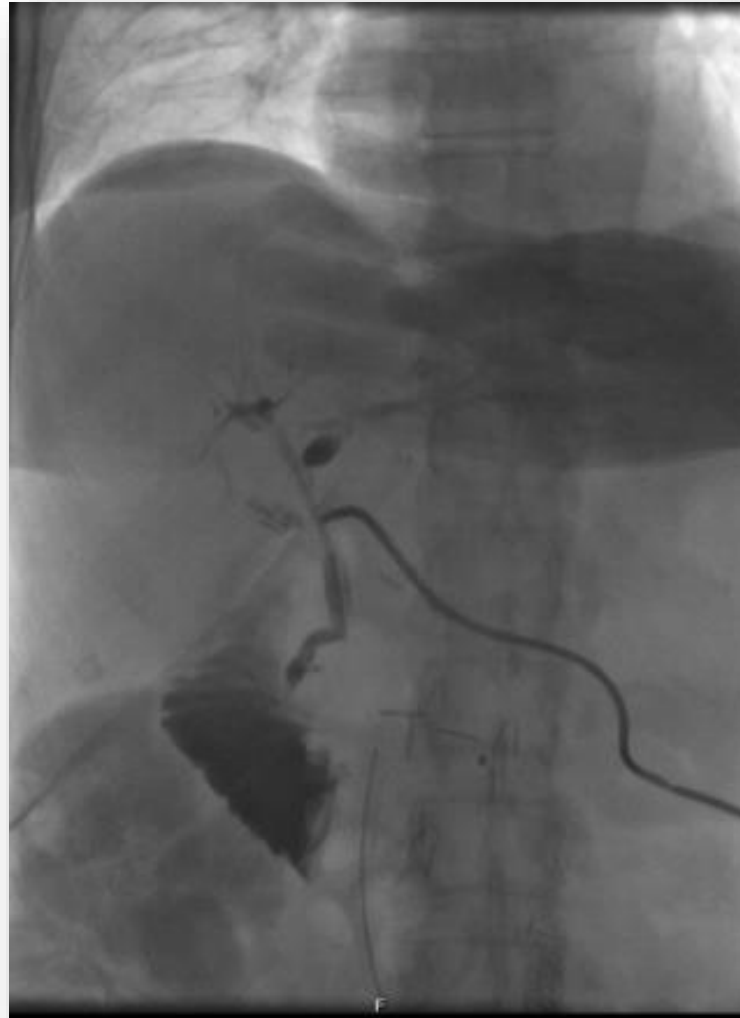

Thankyoufor  
yourattention!

**off the mark**.com

by Mark Parisi

